Level 3 QUIZ SECTION

Please estimate the heart rate, then try to determine if the cardiac activity is rhythmic or arrhythmic and if the QRS complexes are narrow or broad. Can you already make a rhythm diagnosis?

P _____
QRS _____
T _____

ECG 1



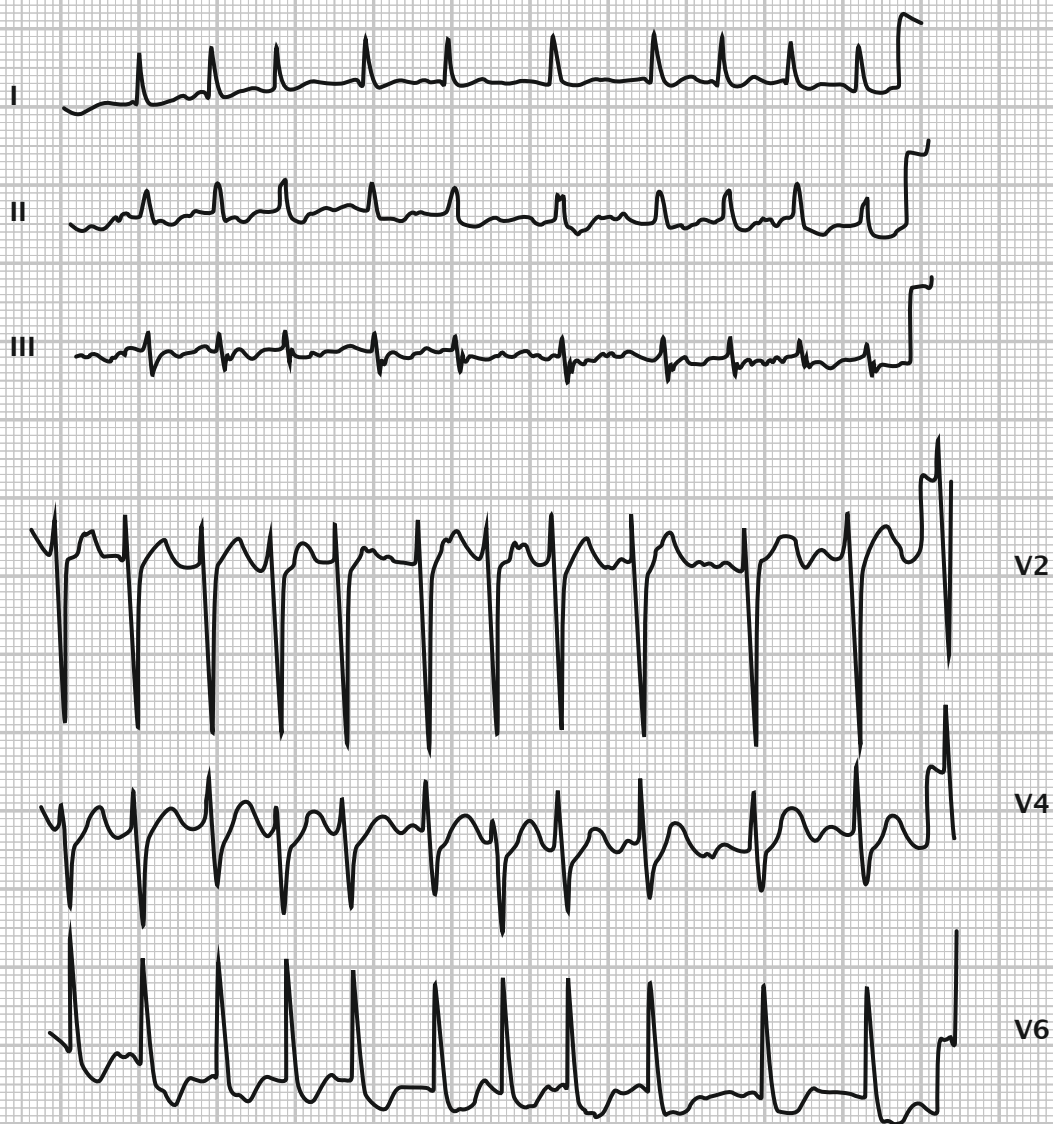

heart rate / min

rhythmic ☐

arrhythmic ☐

narrow QRS ☐

broad QRS ☐

Diagnosis:

☐ sinus tachycardia

☐ atrial tachycardia

☐ AVNRT or AVRT

☐ ventricular tachycardia

☐ other:

P _____
 QRS _____
 T _____

ECG 2



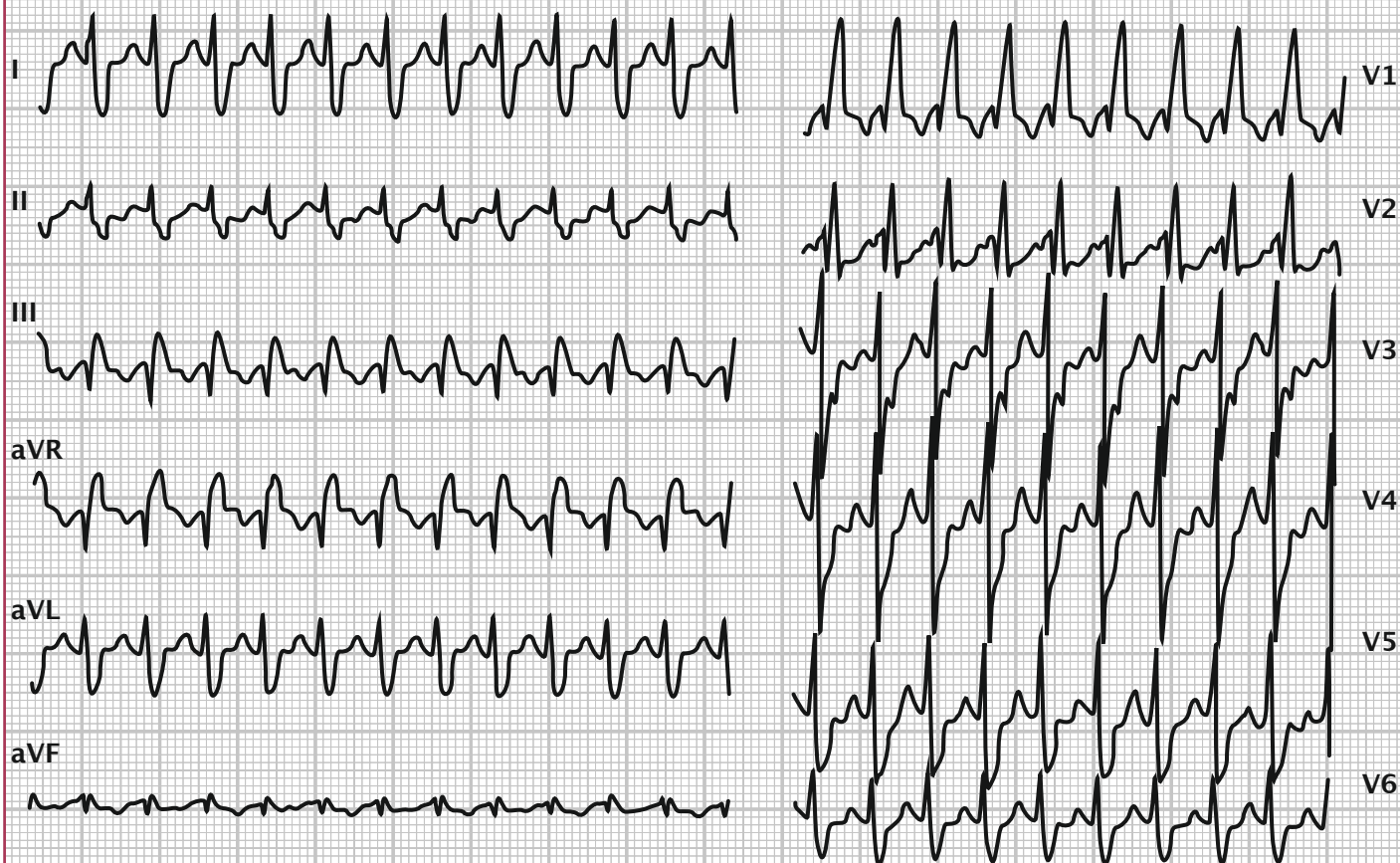

heart rate / min

rhythmic ☐ arrhythmic ☐
 narrow QRS ☐ broad QRS ☐

Diagnosis:

- ☐ sinus tachycardia
☐ atrial tachycardia
☐ AVNRT or AVRT
☐ ventricular tachycardia
☐ other:

P _____
 QRS _____
 T _____

ECG 3



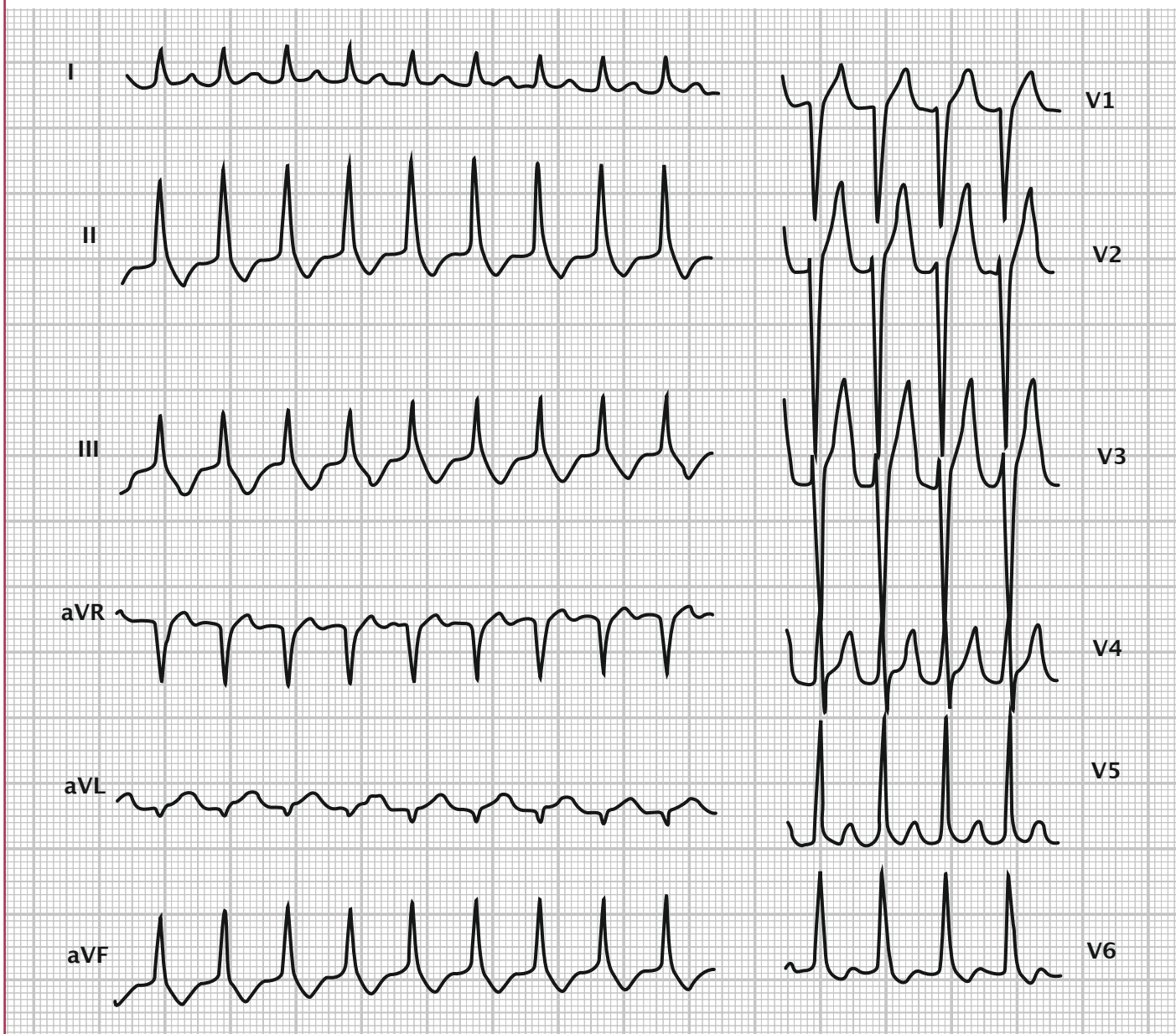

heart rate / min

rhythmic ☐ arrhythmic ☐
 narrow QRS ☐ broad QRS ☐

Diagnosis:

☐ sinus tachycardia
☐ atrial tachycardia
☐ AVNRT or AVRT
☐ ventricular tachycardia
☐ other:

P _____
 QRS _____
 T _____

ECG 4



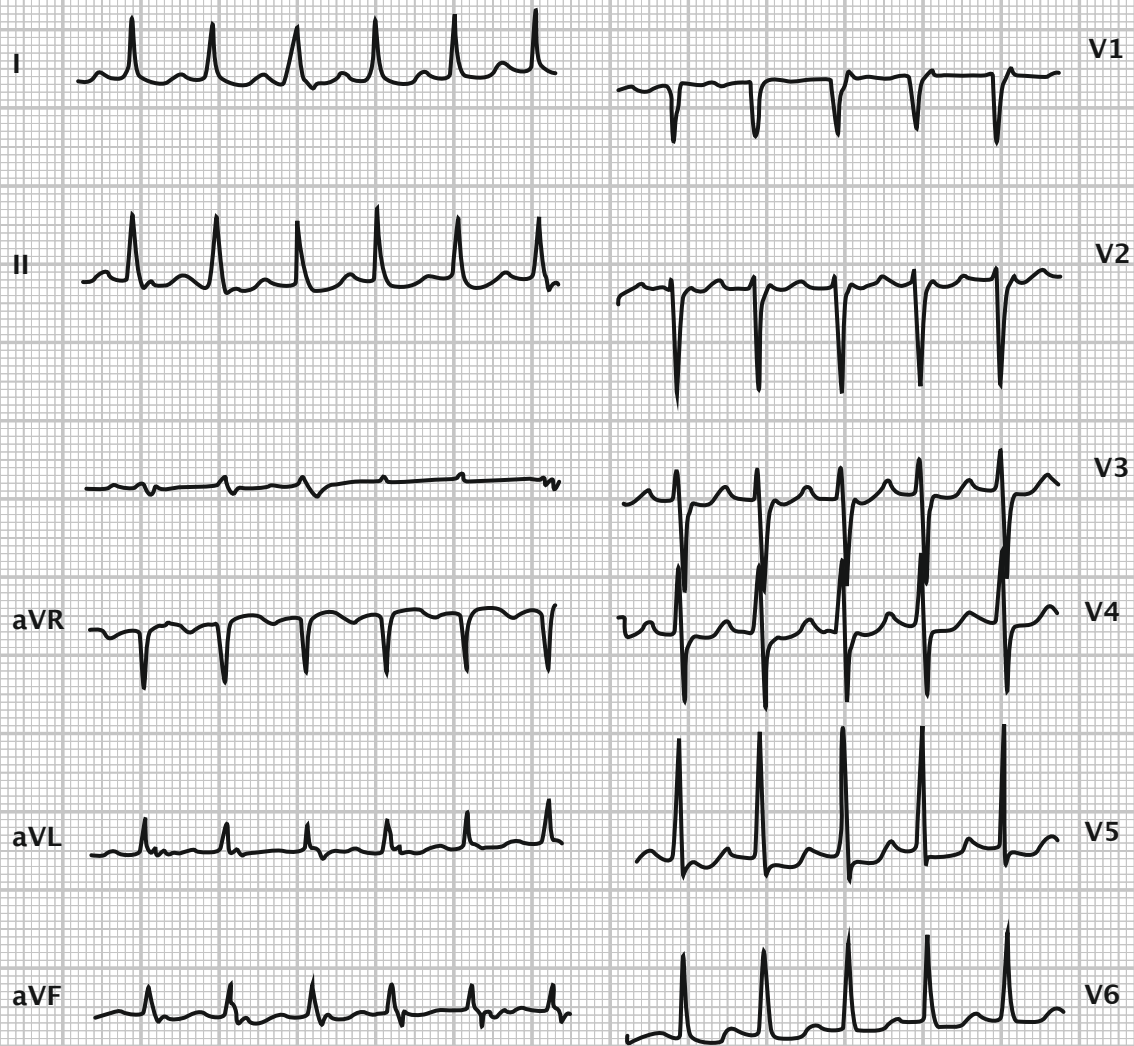

heart rate / min

rhythmic ☐ arrhythmic ☐
 narrow QRS ☐ broad QRS ☐

Diagnosis:

☐ sinus tachycardia
☐ atrial tachycardia
☐ AVNRT or AVRT
☐ ventricular tachycardia
☐ other:

P _____
QRS _____
T _____

ECG 5

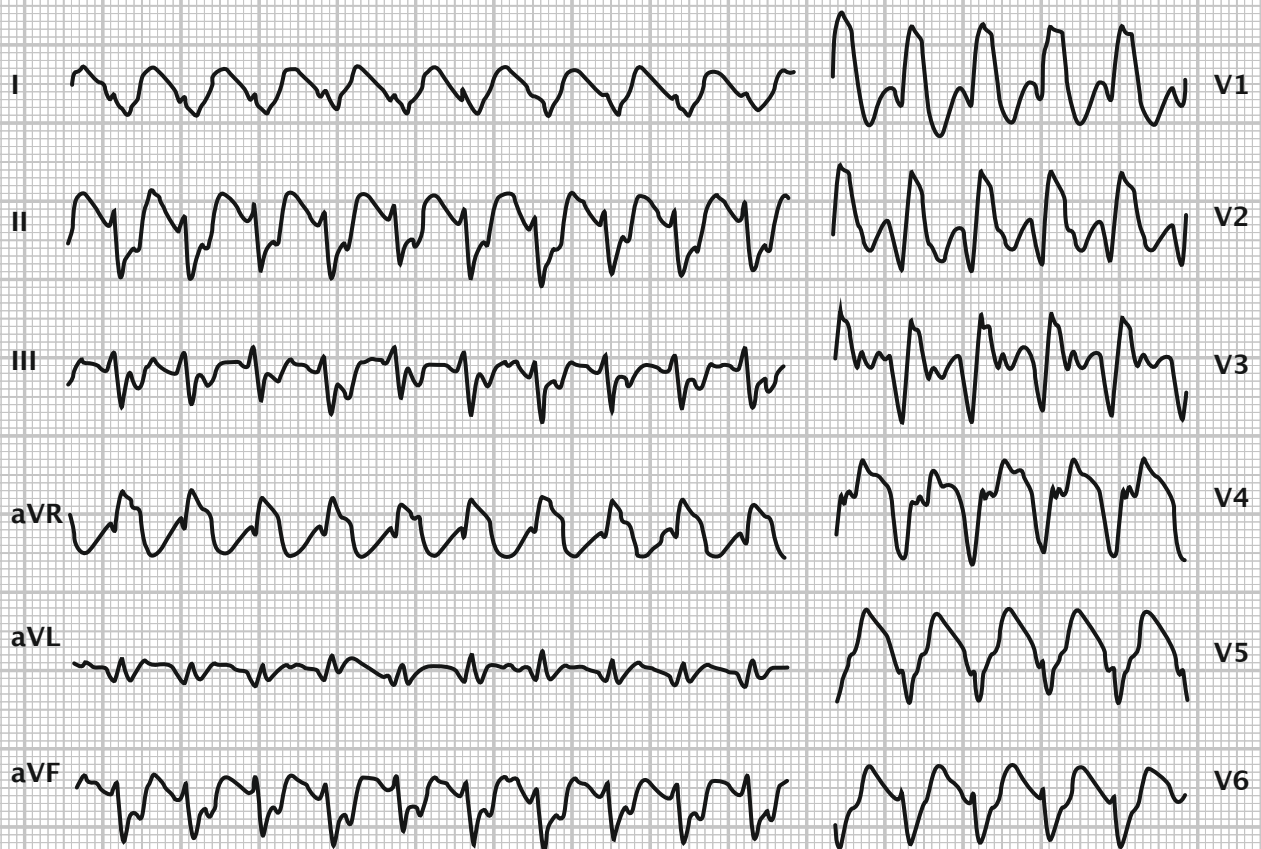

heart rate / min

rhythmic ☐ arrhythmic ☐
narrow QRS ☐ broad QRS ☐

Diagnosis:

☐ sinus tachycardia
☐ atrial tachycardia
☐ AVNRT or AVRT
☐ ventricular tachycardia
☐ other:



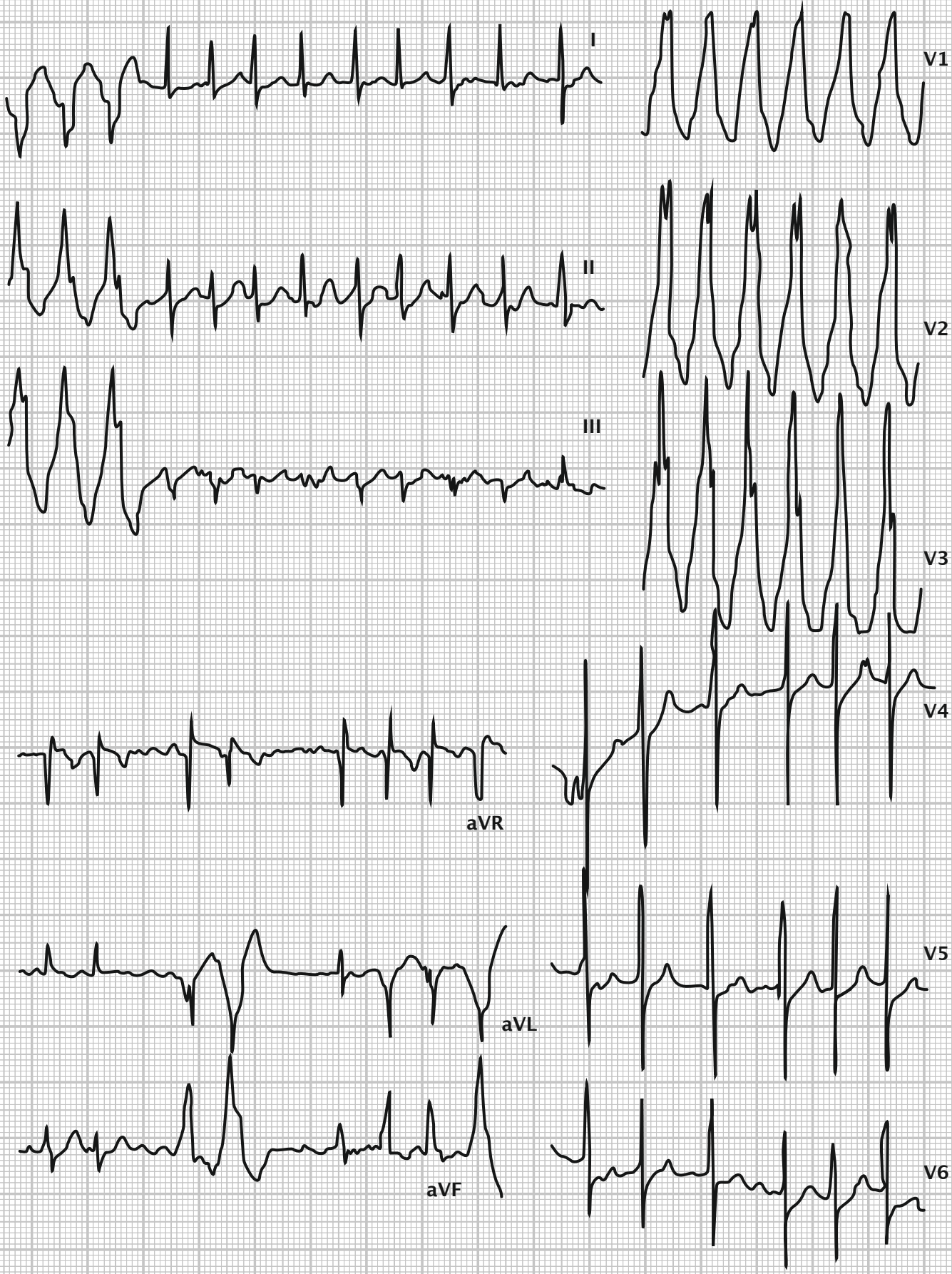

heart rate / min

rhythmic	☐	arrhythmic	☐
narrow QRS	☐	broad QRS	☐

Diagnosis:

☐ sinus tachycardia	☐ AVNRT or AVRT
☐ atrial tachycardia	☐ ventricular tachycardia
☐ other:	

P _____
QRS _____
T _____

ECG 7



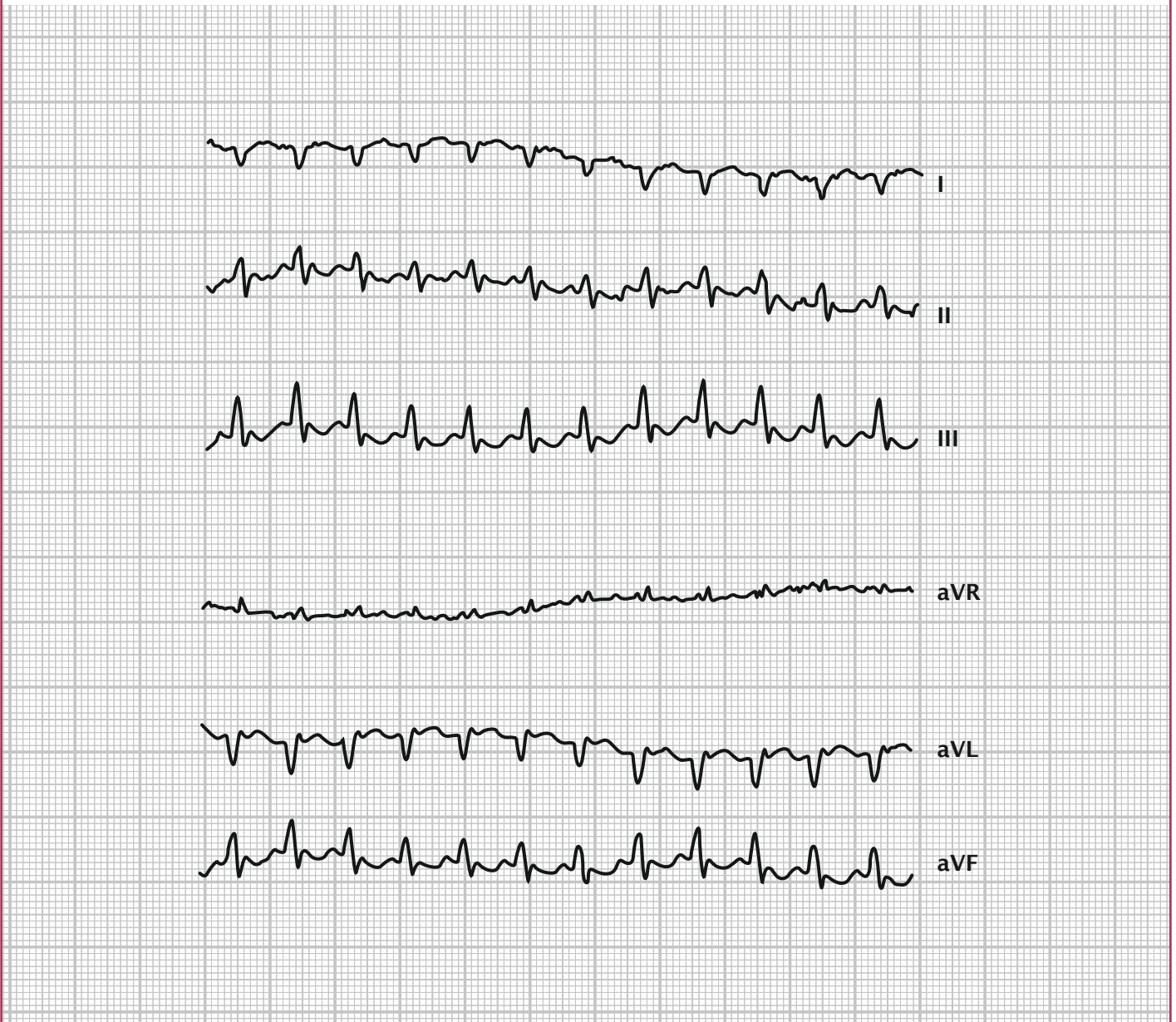

heart rate / min

rhythmic ☐ arrhythmic ☐
narrow QRS ☐ broad QRS ☐

Diagnosis:

☐ sinus tachycardia
☐ atrial tachycardia
☐ AVNRT or AVRT
☐ ventricular tachycardia
☐ other: